



PATIENT

Huggy Bear Weakland

PRESENTING CLINICAL SIGNS

History: Tachycardia with arrhythmia noted on exam.
Echo results (10/12/21 EL): WNL

SPECIES

Feline

ELECTROCARDIOGRAPHIC FINDINGS *Note: Single lead ECGs are evaluated as a rhythm strip. Morphology/MEA cannot be definitively commented on.

BREED

DSH

A three lead ECG is available; 25mm/s assumed (not labeled), 5mm/mV. The average heart rate is 220bpm with a regular rhythm. The rhythm is sinus in origin, with a p for every QRS complex and vice versa. The P and QRS morphologies are positive. No ectopic beats, pauses or other dysrhythmias observed.

SEX

Male Neutered

ECG diagnosis: Normal sinus tachycardia.

INTERPRETATION OF THE FINDINGS & FURTHER RECOMMENDATIONS

Normal ECG with no evidence of dysrhythmias. If these findings do not reflect what was ausculted on exam (ie premature beats), a longer recording or potentially 24 hospitalization for ECG monitoring may be necessary as holter monitors are poorly tolerated in most cats.

AGE

14years

No treatment is indicated. Monitor for signs of sustained arrhythmias, include acute lethargy or collapse.

WEIGHT

8.44lbs

IMAGES



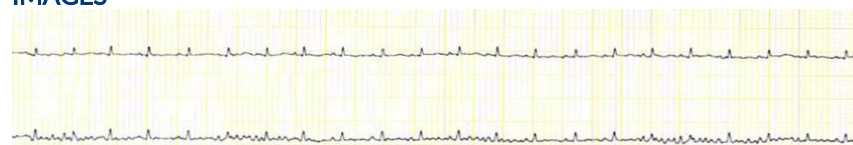

Sinus tachycardia

INTERPRETED BY

Maggie Machen Lamy,
DVM, DACVIM
(Cardiology)

The information and recommendations provided are based on the images presented by the referring veterinarian. No evaluation can be communicated regarding pathology that was not visible in the image/video clips provided.

IMAGING PERFORMED BY

Dr. Striano-Kaplan

Thank you for this referral. This report was generated using transcription software, and minor dictation errors may be present. If the clinical or image interpretation does not parallel your findings or if I can be of any further assistance please contact me.

Maggie Machen Lamy, DVM
Diplomate of the American College of Veterinary Internal Medicine (Cardiology)

HOSPITAL NAME

Ramsey Veterinary
Hospital

REFERRING VET

Dr. Striano-Kaplan

INVOICE

21527

DATE

10/14/21